

# Rapidly Involving Congenital Hemangioma, Report of a Clinical Case

Dr. Marta Torres Díaz, Dr. Sara Comellas Cruzado & Dr. Carolina Moreno Hurtado

#### INTRODUCTION

Congenital hemangiomas are benign vascular tumors fully developed at the time of delivery, in which the proliferative phase occurs exclusively in utero, so they never increase in size (1). The incidence is similar in both sexes and there are four types according to the International Society for the Study of Vascular Anomalies (ISSVA), rapidly involuting congenital hemangioma (RICH), non-involuting congenital hemangioma (NICH) and slowly and partially involuting congenital hemangiomas (SICH and PICH) (2)(3). We present the case of a newborn male with a vascular tumor in the right knee.

Born at term by eutocic delivery after a controlled pregnancy with normal prenatal ultrasounds, the examination presented a rounded, painless, delimited and purplish mass in the right knee measuring about 5x5 cm (Figure 1). The lesion is neither friable or ulcerated. There are no other skin lesions. Femoral pulses are present and symmetrical. Cardiopulmonary auscultation is normal and there are no signs of heart failure.

Keywords: NA

Classification: NLM Code: WI 700

Language: English



LJP Copyright ID: 392823

London Journal of Medical and Health Research





# Rapidly Involving Congenital Hemangioma, Report of a Clinical Case

Dr. Marta Torres Díaza, Dr. Sara Comellas Cruzado & Dr. Carolina Moreno Hurtado

### INTRODUCTION

Congenital hemangiomas are benign vascular tumors fully developed at the time of delivery, in which the proliferative phase occurs exclusively in utero, so they never increase in size (1). The incidence is similar in both sexes and there are four types according to the International Society for the Study of Vascular Anomalies (ISSVA), involuting congenital hemangioma rapidly (RICH), non-involuting congenital hemangioma (NICH) and slowly and partially involuting congenital hemangiomas (SICH and PICH) (2)(3).

We present the case of a newborn male with a vascular tumor in the right knee.

Born at term by eutocic delivery after a controlled pregnancy with normal prenatal ultrasounds, the examination presented a rounded, painless, delimited and purplish mass in the right knee measuring about 5x5 cm (Figure 1). The lesion is neither friable or ulcerated. There are no other skin lesions. Femoral pulses are present and symmetrical. Cardiopulmonary auscultation is normal and there are no signs of heart failure.

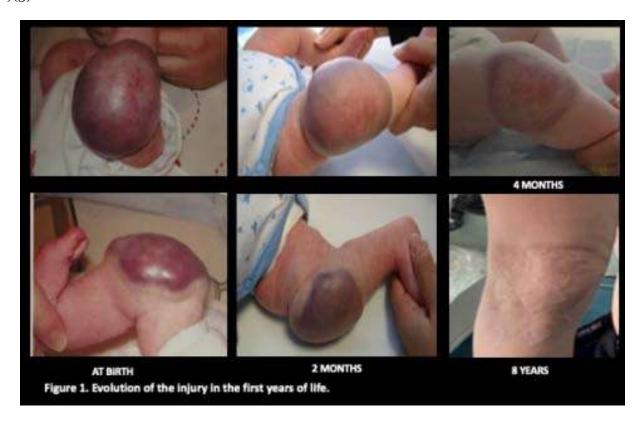

Doppler ultrasound was performed at birth, hyperechogenic visualizing mass with serpingine structures in its thickness with Doppler uptake and high-velocity arterial and venous flow, compatible with a vascular anomaly such as a vascular tumor (4).

In initial blood analysis, moderate thrombopenia and normal coagulation. Assessed by Children's Cardiology, normal electrocardiogram echocardiogram, minimal shunt from left to right through the foramen ovale in closing pathways with no evidence of ventricular dysfunction.

The study was completed with Magnetic Resonance (MRI), confirming a soft tissue tumor circumscribed in the anterior aspect of the right knee measuring 6.8 cm x 6.4 cm x 2.1 cm. The lesion appears isointense on T2 sequences with

few serpinginous tubular structures with flow voids inside compatible with blood vessels. It presents varicose veins draining the Greater Saphena (SM) on the anterointernal aspect of the thigh. (Figure 2).

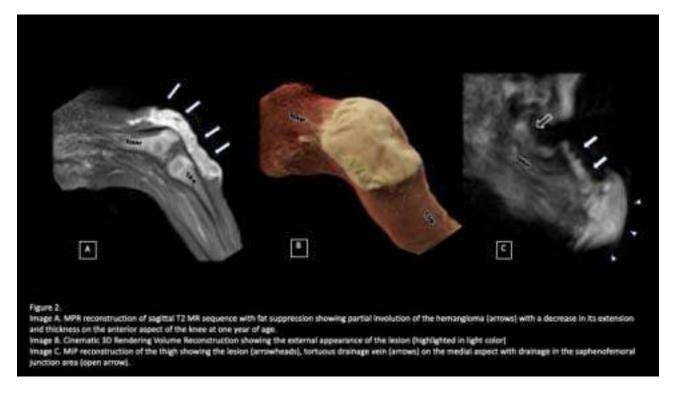

Due to its full development at birth, its location and the absence of T2 hyperintensity and prominent flow voids on MRI, congenital hemangioma was considered the most likely diagnosis.

A wait-and-see attitude was decided, confirming during follow-up the progressive reduction in the size of the hemangioma (Figure 1) with normalization of platelet numbers in control analysis and disappearance of the shunt.

At one year of age, the mother reports that she sometimes has a lump in the right inguinal region. On examination, he presented a smaller vascular lesion in the right knee and a tumor in the root of the right thigh with varicosities on the anteromedial aspect of the thigh.

MID Doppler was performed, verifying that the clinical tumor corresponds to the dilated and incompetent arch of the SM, probably related to hyperflow of the varicosities visualized on MRI.

In subsequent controls, complete involution was confirmed at two years of age with residual skin atrophy on the anterolateral aspect of the knee with collateral vascularization that did not increase with the valsalva. The inguinal lump was reduced until it completely disappeared and the patient is currently leading a normal life without limitation or discomfort in the area.

We can conclude that this is a rapidly involuting congenital hemangioma (RICH). According to the ISSVA classification, it is a benign vascular tumor, which has regressed, with only mild hyperpigmentation and skin atrophy persisting.

They can present as violaceous tumors with telangiectasias and phlebectasias, hard pinkish bulging nodules with pale halos, compact and lobulated tumors with normal superficial skin color, or infiltrated violaceous plaques with a bluish halo.

We must perform a differential diagnosis with the rest of vascular tumors to avoid unnecessary aggressive behavior since their evolution, prognosis and treatment are different (5). Due to the involution of the lesion, we ruled out other benign vascular tumors, such as infantile hemangioma or NICH hemangioma and tufted angioma.

As the thrombopenia resolved and there was no consumption coagulopathy, we rejected the hypothesis of more aggressive vascular tumors such as kaposiform hemangioendothelioma. The MRI characteristics, age, circumscribed nature with absence of congenital lymphedema and rapid progression made the possibility of epithelioid hemangioendothelioma and angiosarcoma unlikely (6).

RICH hemangiomas present more or less complete involution before the first year of life, with conservative treatment being sufficient in most cases. Pharmacological treatment is ineffective and excision exceptional. However, NICH hemangiomas do not present significant changes during their childhood, making their surgical removal necessary. ITS appearance requires an appropriate differential diagnosis with other soft tissue vascular tumors of the newborn of a locally aggressive and even malignant nature to choose the most appropriate management.

### **REFERENCE**

- Vallés Arenes M, Esteve Martínez A, García García J, Guixeres Esteve M. Hemangioma congénito rápidamente involutivo en recién nacido. Anales de Pediatría 98 (2023): 395-396.
- 2. Baselga Torres E, Alarcón Pérez CE. Anomalías vasculares. Pediatr Integral 2021; XXV (3): 128.e1-128.e22.
- 3. Morán-Villaseñor E, Campos-Cabrera B, García-Romero M, Durán-McKinster C. Anomalías vasculares más frecuentes en pacientes pediátricos. Parte 1: Tumores vasculares. Acta Pediatr Mex 2020; 41(1): 26-39.
- 4. Melgosa Ramos J, Díaz-Corpas T, Santos-Alarcón S, Galarreta Pascual M et al. Características clínicoepidemiológicas y

- consideraciones terapéuticas de los hemangiomas congénitos e infantiles de un hospital de tercer nivel durante un periodo de 3 años: estudio comparativo y revisión de la literatura. Actas Dermo-Sifiliográficas 2023; 114 (7): 631-635.
- 5. Larralde M, Solé J, Luna P, Mosquera T, Abad M. Hemangiomas congénitos rápidamente involutivos. Serie de 25 casos. Arch Argent Pediatr 2014; 112(3): e61-e65.
- 6. López Almaraz R, López Gutiérrez JC, Belendez Bieler C, Herrero Hernández A, Mateos González ME, Ramírez Villar G. Tumores vasculares en la infancia. An Pediatr (Barc). 2010; 72 (2): 143.e1-143.e15.